- Standardized View of data on patient channel
- Includes Images and ECGs
- Ability to Print or Save PDF
- 01) View Patient Details
 - Tap Ellipsis (...)
- 02 View PSR
- 03 Print Dialog
 - Print
 - Save as PDF

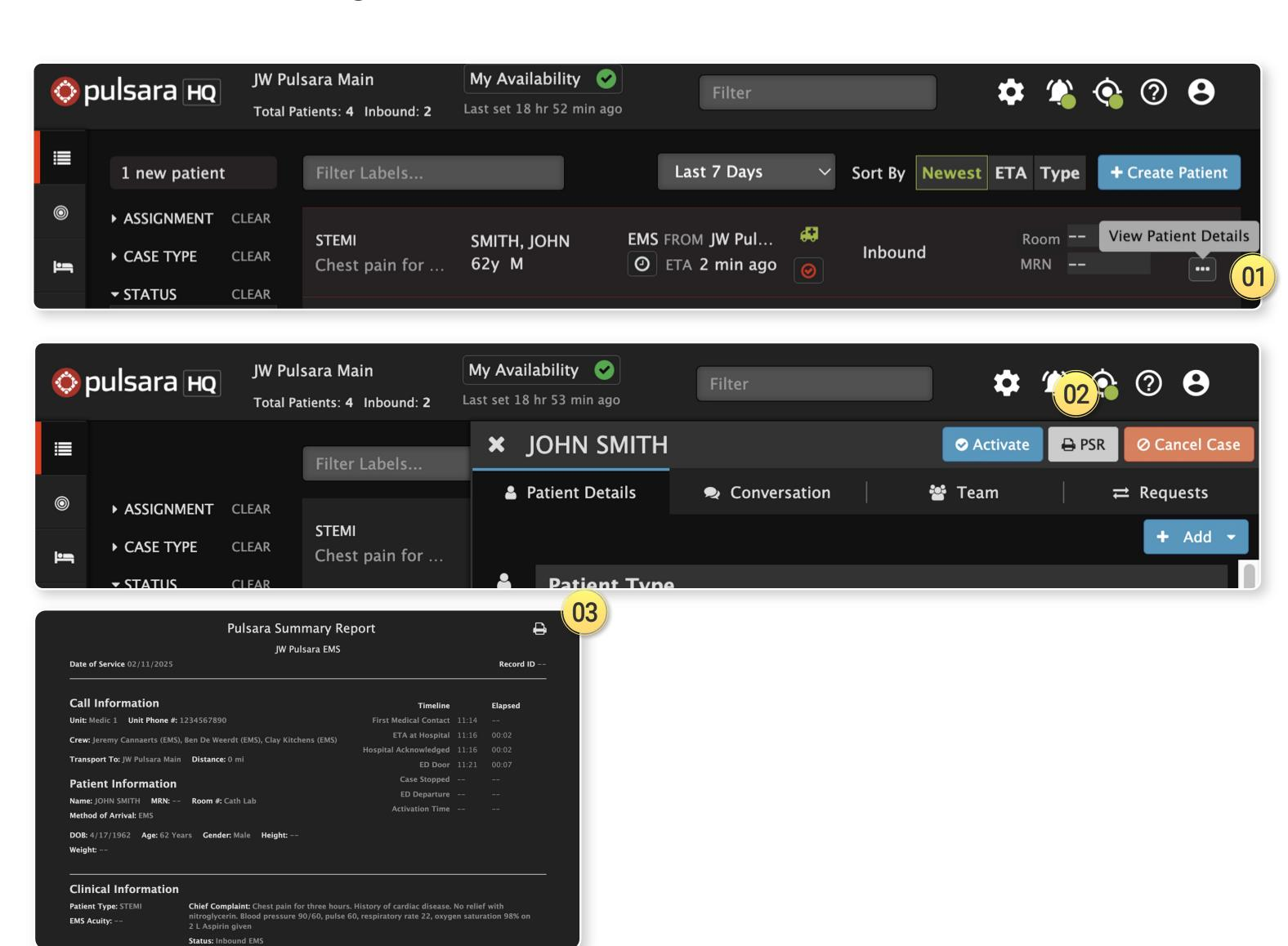

Pulsara Summary Report (PSR)

- Standardized View of data on patient channel
- Includes Images and ECGs
- Ability to Print or Save PDF

Pulsara Summary Report



JW Pulsara EMS

Date of Service 02/11/2025 Record ID --

Call Information	Timeline		Elapsed
Unit: Medic 1 Unit Phone #: 1234567890	First Medical Contact	11:14	
Crew: Jeremy Cannaerts (EMS), Ben De Weerdt (EMS), Clay Kitchens (EMS)	ETA at Hospital	11:16	00:02
Transport To: JW Pulsara Main Distance: 0 mi	Hospital Acknowledged	11:16	00:02
	ED Door	11:21	00:07
Patient Information	Case Stopped		
Name: JOHN SMITH MRN: Room #: Cath Lab	ED Departure		
Method of Arrival: EMS	Activation Time		

Clinical Information

Patient Type: STEMI

EMS Acuity: --

Chief Complaint: Chest pain for three hours. History of cardiac disease. No relief with nitroglycerin. Blood pressure 90/60, pulse 60, respiratory rate 22, oxygen saturation 98% on

2 L Aspirin given
Status: Inbound EMS

DOB: 4/17/1962 Age: 62 Years Gender: Male Height: --

Vitals:

Weight: --

No vital signs have been added for this patient.

Pulsara Summary Report (PSR)

- Standardized View of data on patient channel
- Includes Images and ECGs
- Ability to Print or Save PDF

01) View Patient Details

Tap Ellipsis (...)

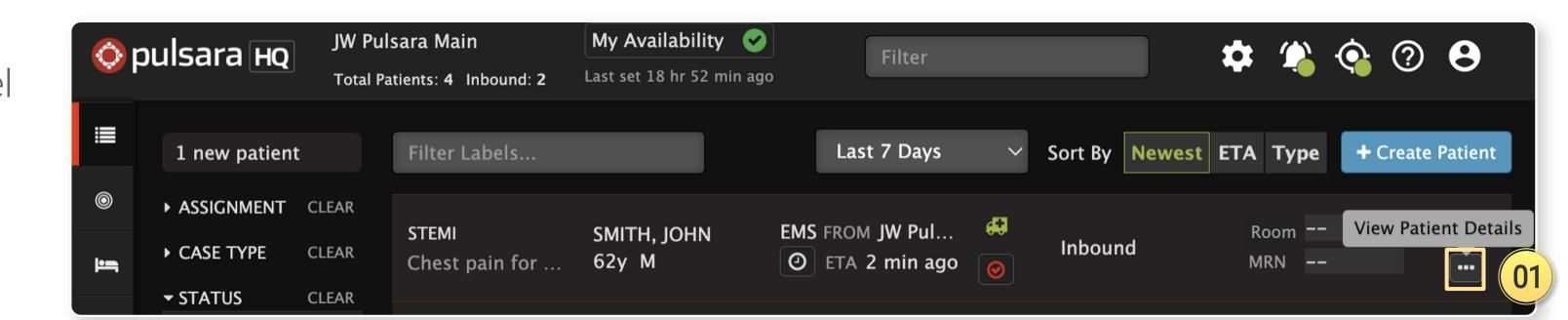

- Standardized View of data on patient channel
- Includes Images and ECGs
- Ability to Print or Save PDF
- 01) View Patient Details
 - Tap Ellipsis (...)
- 02 View PSR

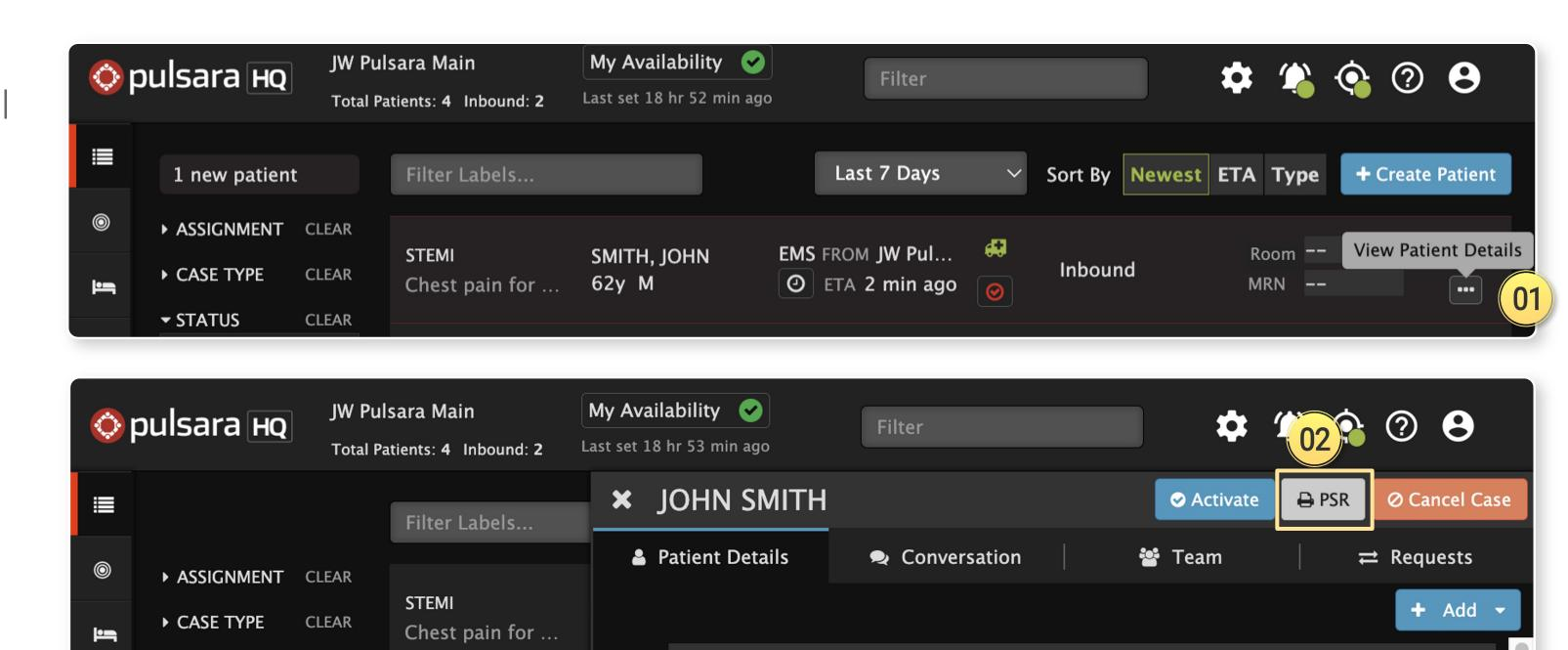

Pulsara Summary Report (PSR)

- Standardized View of data on patient channel
- Includes Images and ECGs
- Ability to Print or Save PDF
- 01) View Patient Details
 - Tap Ellipsis (...)
- 02 View PSR

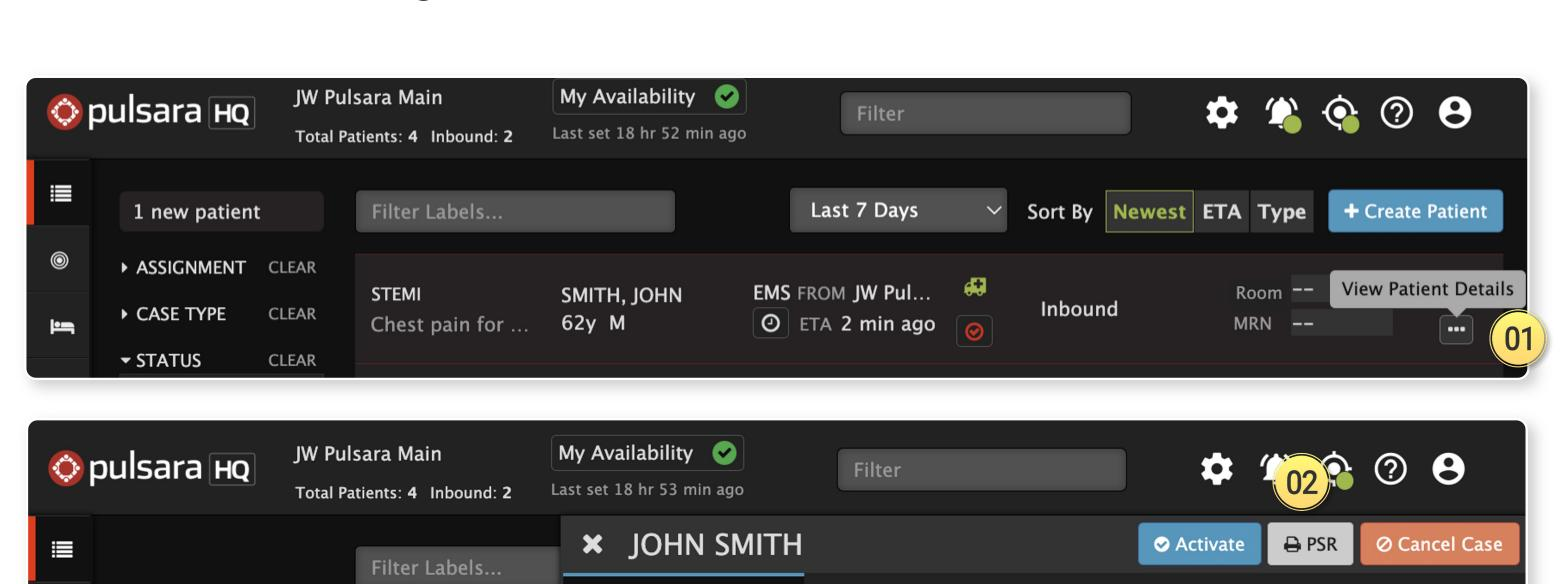

Conversation

≠ Requests

+ Add →

Team

Patient Details

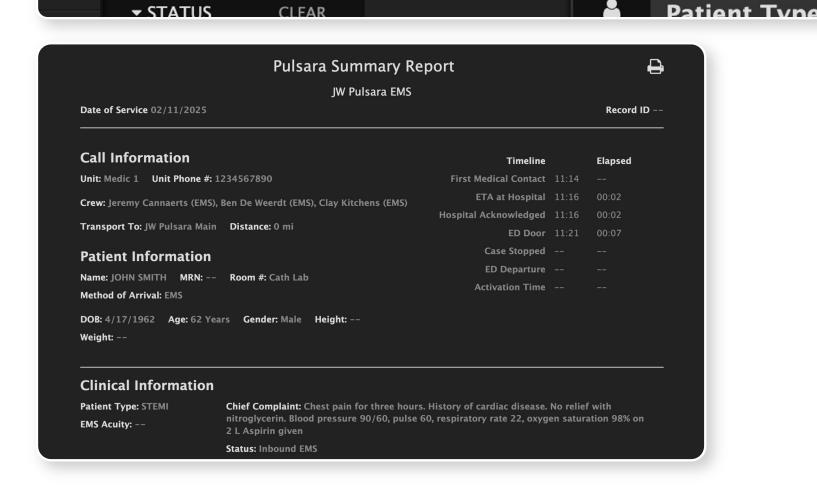

STEMI

Chest pain for ...

▶ ASSIGNMENT CLEAR

CLEAR

CASE TYPE

Clinical Information

Status: Inbound EMS

Chief Complaint: Chest pain for three hours. History of cardiac disease. No relief with nitroglycerin. Blood pressure 90/60, pulse 60, respiratory rate 22, oxygen saturation 98% on

Patient Type: STEMI

- Standardized View of data on patient channel
- Includes Images and ECGs
- Ability to Print or Save PDF
- 01) View Patient Details
 - Tap Ellipsis (...)
- 02 View PSR
- 03 Print Dialog
 - Print
 - Save as PDF

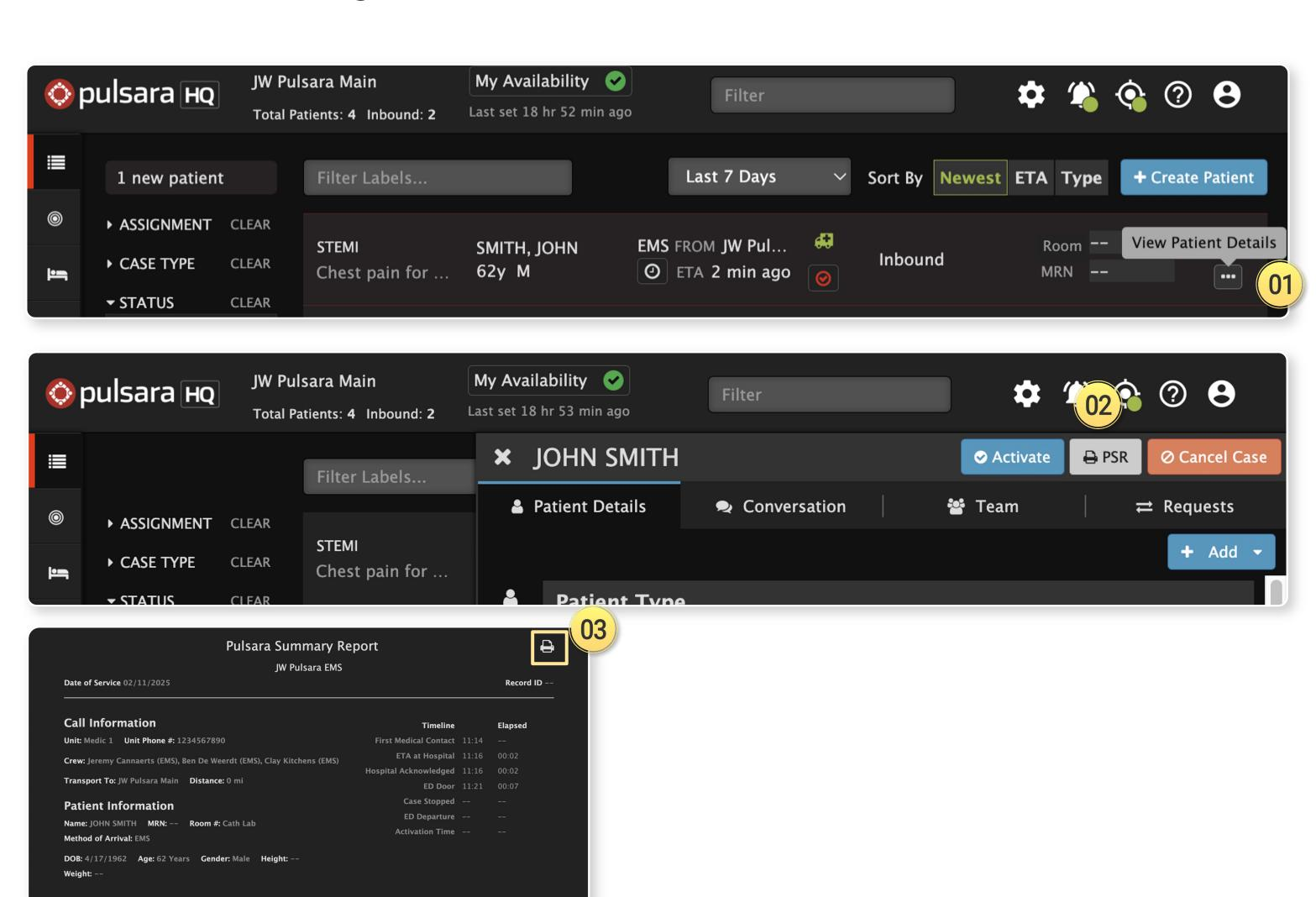

- Standardized View of data on patient channel
- Includes Images and ECGs
- Ability to Print or Save PDF
- 01) View Patient Details
 - Tap Ellipsis (...)
- 02 View PSR
- 03 Print Dialog
 - Print
 - Save as PDF

